

SCIENCE & TECHNOLOGY

Journal homepage: http://www.pertanika.upm.edu.my/

Short Communication

Impact of Chronic Khat Chewing on Carotid Doppler Flow Velocities and Indices in Yemeni Volunteers

Ameen Mohsen Amer^{1*}, Elsafi Ahmed Abdalla² and Caroline Edward Ayad²

¹Department of Health Sciences, Faculty of Medicine and Health Sciences, University of Science and Technology, Yemen ²Sudan University of Science and Technology, College of Medical Radiological Science, Khartoum, Sudan

ABSTRACT

Chewing Khat is considered as a major deep-rooted sociocultural habit in Yemen. This custom has been causing various health problems. Using Doppler ultrasonography, this study assessed the changes that occurred in bilateral carotid arteries' flow velocities and Doppler indices in Yemenis who regularly chewed Khat for years. Convenient sampling was conducted from August 2017 to August 2018 for 384 participants of whom 179 were excluded and the sample size became 205 participants including 108 (52.7%) Khat chewers and 97 (47.3%) non-Khat chewers. The mean age of the sample was 28.29 ± 7.0 years. In all cases, the carotid Doppler ultrasound scanning protocol, based on the standards of American Institute of Ultrasound in Medicine, was performed to measure carotid Doppler velocities and indices, in addition to internal carotid flow volume. The Khat chewing information of participants was obtained by a standardized questionnaire, and SPSS was used for result analysis. There were differences in systolic velocities between Khat chewers and non-chewers with lower values for the chewers, and they were significant in the right common carotid artery and in the internal carotid artery. The carotid Doppler indices, except the right

ARTICLE INFO

Article history: Received: 01 December 2019 Accepted: 07 April 2020 Published: 16 July 2020

E-mail addresses: a.alfalahi@ust.edu, aminalflahi@gmail.com (Ameen Mohsen Amer) Dr.elsafi@gmail.com (Elsafi Ahmed Abdalla) carolineayad@yahoo.com (Caroline Edward Ayad) * Corresponding author internal carotid artery, were significantly decreased, and the Right internal carotid artery blood flow volume was significantly increased among Khat chewers compared to that of non-chewers. Moreover among Khat chewers, Doppler indices and most of the peak systolic velocities had a significantly negative correlation with the Khat chewing period. Therefore, this study may provide

ISSN: 0128-7680 e-ISSN: 2231-8526 an interpretation of the high prevalence of hemorrhagic stroke among Yemeni population in their middle age, and suggest the mechanism that may cause this type of stroke. More studies are recommended to confirm this finding using the transcranial Doppler technique.

Keywords: Carotid, chronic Khat chewing, Doppler index, Doppler velocity, Yemen

INTRODUCTION

In Yemen, Khat (qat, kat) chewing is considered as a major deep-rooted sociocultural phenomenon. Khat is an evergreen shrub belonging to the Celastraceae family that was named by a botanist, Peter Forsskal who uttered "Catha" (referred to the Catha edulis tree) from the Arabic name "Khat" (Numan, 2012).

Earlier, the clinical observation concluded that Khat had amphetamine-like properties. Then in subsequent chemical analysis, it was suggested that the fresh Khat leaves contained a number of compounds, including phenylalkylamine compounds (alkaloids) such as norpseudoephedrine (cathine) and alpha aminopropiophenone (cathinone) (Hassan et al., 2007). The latter is the main active ingredient in fresh Khat leaves (Kalix, 1990) which is pharmacologically similar and structurally related to amphetamine (Hassan et al., 2007).

Chewing Khat evidently leads to a significant rise of arterial systolic and diastolic blood pressure and pulse rate (Hassan et al., 2005; Hassan et al., 2007; Yehia, 2015), and it is an established risk factor for cardiovascular disease with cigarette smoking (Tesfaye et al., 2008).

Because the regular Khat chewing is associated with the increased diastolic blood pressure resulting from the effect of Cathinone as a peripheral vasoconstrictor, the sustained effect on the cardiovascular system may occur that can contribute to the elevation of blood pressure at the population level (Geta et al., 2019; Mega & Dabe 2017; Getahun et al., 2010; Andualem et al., 2002). Furthermore, the regular intake of Khat is associated with an increased risk of acute myocardial infarction (Al-Motarreb et al., 2005).

The flow velocities were increased and the Doppler indices were decreased when assessing the immediate effect of Khat chewing on Doppler hemodynamics of common carotid arteries (Ibrahim et al., 2017). Doppler ultrasonography scan is non-invasive and appropriate for the bedside examination. With the measuring of flow volumes in the carotid arteries (CAs), this technique has been used to detect extracerebral blood flow among healthy populations. Doppler's indices; resistive index (RI) and pulsatility index (PI) are common parameters for characterizing the waveform to translate the vascular resistance (Ibrahim et al., 2017).

Originally, Pourcelot (1976) introduced RI to assess peripheral vascular diseases. The RI and PI have become important parameters in studying the effect of many diseases on vascularity in different organs, then, according to Ibrahim et al. (2017), they are used to assess the effects of Khat chewing on CAs hemodynamics.

To our knowledge, no study has been investigated the accumulative effects of chronic Khat chewing on CAs hemodynamics. Therefore, the study aimed to determine the effect of chronic Khat chewing on the Doppler flow velocities and indices of CAs in order to estimate its effect on the vascular system and cerebral perfusion.

MATERIALS AND METHODS

For this prospective study, Two radiologists approved the procedures, and a qualified sonographer, who had a Master degree in medical diagnostic ultrasound and seven years field experience, performed imaging of bilateral CAs using Doppler ultrasonography to measure the peak systolic velocity (PSV), end diastolic velocity (EDV), resistivity index (RI), and pulsatility index (PI) among 384 Yemeni participants conveniently selected according to the Table of Krejcie and Morgan (1970). After applying the inclusion and exclusion criteria, the sample size became 205 participants divided into two groups; Khat chewers (n = 108) and non-Khat chewers (n = 97). Then, flow volume was calculated in the bilateral internal carotid arteries (ICAs).

The demographic data were obtained from participants including age, governorate, occupation, and body mass index. Then the information of their chewing Khat habit were collected including the daily duration of chewing in hours and the period of chewing in years using a standardized questionnaire and data collection sheet.

Participants were scanned in the Radiology Department of University of Science and Technology Hospital (USTH), Sana'a, Yemen, from August 2017 to August 2018, using a high-resolution ultrasound system (model: TUS-Aplio 400 / Toshiba-MEC-US) equipped with a linear high frequency probe (Figure 1).

CAs were scanned to determine Doppler parameters in the supine position with supported knees. The operator seated on the right of the patient. The neck scanning was enhanced by tilting and rotating the head away from the side being examined, with possible appropriate adjustment for the head and neck position. Transducer several positions were used to investigate the CAs in the longitudinal and the short-axis (transverse) views that obtained from different anterior and lateral or posterolateral approaches for getting the best view of vessels. Then sweeping of probe was performed to determine the values of Doppler carotid parameters using the manual and automatic calculation software, with beam angle of Doppler was maintained ≤ 60 degrees at all times. All measurements in spectral Doppler were obtained with a small sample volume (≤ 2 mm) and in the center stream of the flow at the area of the greatest velocity shift (Figure 2 and 3).

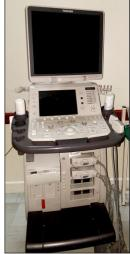

Figure 1. High-resolution ultrasound system (model: TUS-Aplio 400 / Toshiba-MEC-US)

The blood volume of ICAs was calculated, in 98 participants, by measuring the average peak flow velocity times the cross-sectional area of this circular vessel (Blanco, 2015).

ETHICAL CONSIDERATIONS

Formal approval was obtained from the Research Ethics Committee, Faculty of Medicine and Health Sciences at University of Science and Technology Yemen (USTY) (MECA No.: EAC/UST133), and a written agreement was received from the Radiology Department of the USTH. Then the scanning procedures were explained to the participants before taking written informed consents from them.

By applying the inclusion criteria, the study sample includes Yemeni adults (Khat and non-Khat chewers) on condition that they are non-smokers, non-hypertensive, non-diabetic, and without cardiopulmonary disorders, history of severe dyslipidemia and known kidney diseases so as to avoid significant effect in the extracranial blood flow velocities.

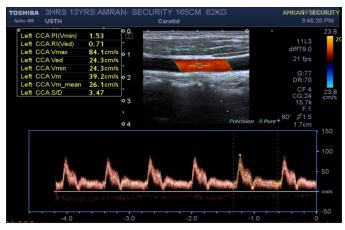

Figure 2. Doppler interrogation of Lt CCA hemodynamics for a Khat chewer participant has a 13 year period of chewing

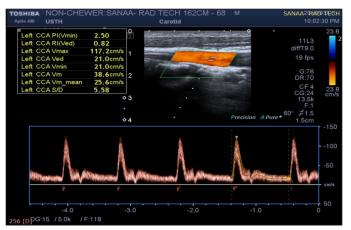

Figure 3. Doppler interrogation of Lt CCA hemodynamics for non-Khat chewer participant

Pertanika J. Sci. & Technol. 28 (3): 1091 - 1103 (2020)

STATISTICAL ANALYSIS

All statistical analyses were achieved by SPSS version 21.0 (SPSS Inc., Chicago, IL, USA). The variables were expressed as mean \pm standard deviation. The normality of data was examined using the Kolmogorov-Smirnov test. An Independent sample t-test was used to compare between the variables with respect to the two groups (Khat and non-Khat chewers). Pearson's correlation was also used to analyze the associations among the variables and to determine their significance. After the analysis, the data were presented using figures and tables. A p-value < 0.05 was considered as statistically significant.

RESULTS

The 205 Yemeni participants; 21 (10.2%) females and 185 (89.8%) males were investigated using Doppler ultrasound. The mean age was 28.3 ranging from 16 to 45 years.

This study showed the differences between Khat and non-Khat chewers regarding Doppler parameters, particularly Doppler indices. These differences were significant in PSV of right common carotid artery (RT CCA), internal carotid artery (ICA), and EDV of both external carotid arteries (ECAs), in addition to RI and PI of bilateral CCAs, and ECAs. Moreover, in the chewers' group, the results showed significant correlations between the period of chewing and the carotid Doppler parameters as follows:

A decreased PSV was observed in all bilateral CAs of the Khat chewers' group compared to those of the non-Khat chewers, and was statistically significant only in the RT CCA (p < 0.001) and RT ICA (p = 0.042).

In the Khat chewers group, the PSV had a significantly negative correlation with the period of chewing only in the RT CCA (p = 0.01), left CCA (LT CCA) (p < 0.001) and ECA (p = 0.005).

A significant increased EDV (p < 0.001) was observed only in the bilateral ECAs of Khat chewers' group compared to that of the non-Khat chewers. Furthermore, the EDV in the bilateral ECAs had a significantly positive correlation with the period of chewing in the RT ECA (p = 0.046) and LT ECA (p < 0.001).

There was no significant difference in Doppler parameters between genders in the Khat Chewers group. Moreover, higher carotid flow velocities in males compared to females were observed in the control group. But this trend did not reach statistical significance except that of RT CCA PSV (p < 0.001).

The ultrasound Doppler machine automatically calculated the Doppler indices of bilateral CAs. The comparison of RI and PI values between the two groups is demonstrated in Table 1 in which a significant difference was noticed with decreased RI and PI in bilateral CAs of Khat chewers, except in LT ICA.

In the Khat chewers' group, Doppler indices had a significantly negative correlation with the period of chewing in the bilateral CAs, except in the RT ICA RI and LT CCA PI (Table 2, Figures 4 and 5).

Doppler	Chewing			Std.	t-test		Doppler	Chev	Chewing		Std.		t-test
index	Status	Z	Mean	Deviation	Sig. (2-tailed)		index	Status	SI	Mean	Deviation	-	Sig. (2-tailed)
RT CCA RI	[chewer	0.	0.7739	0.04767	0.026		RT CCA PI	chewer	/er	1.9072	0.45763		0.000
	non-chewer	0.	0.7884	0.04401				-uou	non-chewer	2.2053	0.49456	56	
RT ICA RI	chewer	0.4	0.6143	0.08511	0.012		RT ICA PI	chewer	/er	1.0879	0.36626		0.000
	non-chewer	0.4	0.6457	0.09150				-uou	non-chewer	1.3101	0.45799	66	
RT ECA RI	chewer	0.5	0.8190	0.07414	0.000		RT ECA PI	chewer	/er	2.3366	0.81658		0.000
	non-chewer	0.5	0.8625	0.08737				-uou	non-chewer	2.8952	1.05374	74	
LT CCA RI	chewer	0.	0.7584	0.04853	0.000		LT CCA PI	chewer	/er	1.8256	0.46958		0.000
	non-chewer	0.0	0.7861	0.05281				-uou	non-chewer	2.1576	0.54098	98	
LT ICA RI	chewer	0.4	0.6079	0.08068	0.701		LT ICA PI	chewer	/er	1.1028	0.34266		0.178
	non-chewer	0.6	0.6124	0.08661				-uou	non-chewer	1.1657	0.32052	52	
LT ECA RI	chewer	0.5	0.8143	0.07303	0.001		LT ECA PI	chewer	/er	2.1790	0.69968		0.000
	non-chewer	0.3	0.8528	0.08805				-uou	non-chewer	2.8276	0.86916	16	
Table 2 <i>Correlation</i>	Table 2 Correlation between Doppler indices of CAs and period of Khat chewing	indices of	CAs and p	veriod of Kh	at chewing								
				RI	I					Id			
Depend	Dependent variable	RT CCA	RT ICA	RT ECA	LT CCA	LT ICA	LT ICA LT ECA	RT CCA	RT ICA	RT ECA	LT CCA	LTICA	LT ECA
Period of Khat	Pearson Correlation	-0.369**	-0.152	-0.319**	-0.319**	-0.193*	-0.395**	-0.264**	-0.190*	-0.318^{**}	-0.185	-0.285**	-0.322**
chewing	Sig. (2-tailed)	0.000	0.117	0.001	0.001	0.045	0.000	0.006	0.049	0.001	0.055	0.003	0.001
(yrs.)	Z	108	108	108	108	108	108	108	108	108	108	108	108
				2									

Ameen Mohsen Amer, Elsafi Ahmed Abdalla and Caroline Edward Ayad

1096

Pertanika J. Sci. & Technol. 28 (3): 1091 - 1103 (2020)

** Correlation is significant at the 0.01 level (2-tailed). * Correlation is significant at the 0.05 level (2-tailed). In the control group, bilateral CCAs Doppler indices were significantly different between the genders (p = 0.01, and 0.008 of RI), and (p = 0.001, and 0.002 of PI) for Right and Left respectively.

 Table 3

 Comparison of internal carotids flow volume between Khat and non-Khat chewers

Donalon Donomoton	Chewing Status	Ν	Mean	Std. Deviation	Sig.
Doppler Parameter					(2-tailed)
RT ICA flow	chewer	49	433.0524	135.56262	0.044
volume (ml/min)	non chewer	49	378.3753	129.33580	
LT ICA flow	chewer	49	491.1616	145.26714	0.060
volume (ml/min)	non chewer	49	438.6129	127.82918	

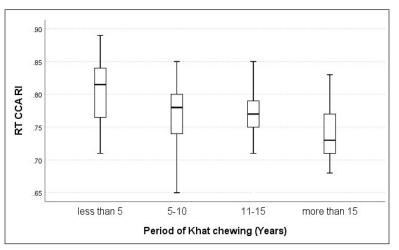

Figure 4. Correlation of right CCA RI with period of Khat chewing

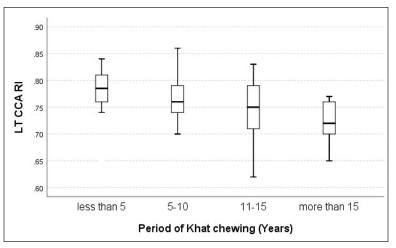

Figure 5. Correlation of left CCA RI with period of Khat chewing

Pertanika J. Sci. & Technol. 28 (3): 1091 - 1103 (2020)

DISCUSSION

This study revealed that the chronic Khat chewing significantly altered the carotids blood hemodynamics by decreasing the PSVs and Doppler indices, in addition to increasing the flow volume as discussed in details below.

In the control group, CAs flow velocities in males were higher compared to females, which supports the previous findings in a healthy adults (Yazici et al., 2005). Also there was no statistical significantly difference in Doppler parameters between genders in the Khat Chewers.

Khat chewing causes increased blood pressure and heart rate (Hassan et al., 2007; Yehia, 2015; Ibrahim et al., 2017), therefore, it is considered a risk factor for cardiovascular complications (Balint et al., 2009; Al-Motarreb et al., 2010; Al Suwaidi et al., 2013).

The decreased PSVs in CAs of Khat chewers compared to those of non-Khat chewers in the current study is consistent with the proven inverse relationship between the velocity and pressure according to physics laws controlling hemodynamics such as Bernoulli principle (Kirsch et al., 2013). This result agrees also with that of Homma et al. (2009) who noticed that the PSV is lower in the hypertensive patient compared to healthy individuals.

These decreased PSVs in the CAs of Khat chewers compared to those of non-Khat chewers were statistically significant in the RT CCA and RT ICA, while the decreased PSVs in addition to the Doppler indices in CAs of Khat chewers was not statistically significant in the LT ICA. This may be attributed, according to Homma et al. (2009), to the probability of slower velocity in the ICA or the effect of anatomical variation in cerebral vessels on ICA, which are anatomically closer in distance to ICA than CCA.

Since Agunloye and Owolabi (2014) reported that the decreased PSVs were associated with stroke, the lower PSVs among Khat chewers in the current study may consolidate that Khat can be a cause of cerebral complications beside causing cardiovascular events (Vanwalleghem et al., 2006; Kulkarni et al., 2012; Balint et al., 2009; Al-Motarreb et al., 2010; Al Suwaidi et al., 2013). Moreover, Ibrahim et al. (2017) indicated that the EDVs in CAs of Khat chewers were mostly increased, which is in line with the current study finding.

To confirm the aforementioned findings, the decrease in RI and PI is mathematically consistent with the decrease in PSVs and the increase in EDVs (Chow et al., 2013). Moreover, the decrease in RI and PI in CAs i.e. leading to low blood resistance in extracranial blood vessels agrees with an increased blood flow volume in bilateral ICAs, that statistically significant in the Right one, of the Khat chewers group compared to non-chewers (Table 3).

Moreover, these findings agree with the results of Ibrahim et al. (2017) who revealed that cerebral perfusion may be affected and increased by Khat chewing.

Since the active gradient in Khat (Cathinone) is pharmacologically similar and structurally related to amphetamine (Wabe, 2011), the decrease in Doppler indices and

increased cerebral perfusion are also noticed as amphetamine impact on cerebral capillary (Russo et al., 1991; Hassan et al., 2007), which may interpret the correlation of amphetamine abuse to hemorrhagic stroke (Westover et al., 2007).

Consequently, a decreased Doppler indices and increased cerebral perfusion may interpret the desirable and acutely psychostimulant effects of Khat chewing including mental alertness, increased energy, wakeful, optimism feelings, increased flow of ideas during activity of studying and enhanced concentration (Balint et al., 2009; Al'Absi, Khalil et al. 2013, Dachew et al., 2015), and also interprets its side effects including intracranial swelling, edema and hemorrhage (Abdul-Mughni et al., 2018).

The correlation between Khat and strokes was proven due to the effect of cathinone on the Central Nervous System (CNS), which finally led to platelets aggregation (Vanwalleghem et al., 2006, Kulkarni et al., 2012). Although this mechanism relates to the ischemic stroke, the mechanism related to the hemorrhagic one correlates with chronic Khat Chewing (Attafi, 2018; Ali et al., 2011; Benois et al., 2009), to the best of our knowledge, has not been established and no study has discussed the cause of increased hemorrhagic strokes among Khat chewers. Nevertheless, it is recommended for further studies (Sallam et al., 2009; Makwana et al., 2017).

Additionally, a study conducted in Sana'a city, Yemen revealed that hemorrhagic strokes happened mostly (51.7%) among patients aged between 15-44 years, and 43.4% of the entire sample were Khat chewers (Sallam et al., 2009). However, another study conducted on Mukalla city, Yemen revealed that the mean age of stroke among the study sample was similar to that noticed in other Middle East countries (Bamekhlah et al., 2014), which was within the 6th and 7th decade with predominance of the ischemic over hemorrhagic type (El-Hajj et al., 2016). This controversial argument resulting from one country can be due to regional and cultural reasons. In Yemeni Northern mountainous areas, Khat is grown and cultivated from hundreds of years (World Bank, 2007; Numan 2012), while it is not cultivated in Southern coastal areas (World Bank, 2007).

Therefore, Khat chewing could be one of the main causes of hemorrhagic stroke in Yemen, and it may become like untreated hypertension (Woo et al., 2004).

Accordingly, this is the first study that reveals and discusses the mechanism of hemorrhagic stroke based on the significantly decreased resistance of extracranial and cranial blood flow among Khat chewers.

When evaluating the Doppler parameters in CAs among the Khat chewers' group itself, it was revealed that the RI, PI and most of the PSVs had a negatively significant correlation with the period of chewing indicating that these Doppler parameters decrease with the increasing period of chewing (Table 2, Figures 4 and 5), which confirmed and supported the previous findings in the comparison between Khat and non-Khat chewers' groups.

These results with the results of Balint et al. (2009), Al-Motarreb et al. (2010) and Al Suwaidi et al. (2013), who reported that chronic Khat chewing has obvious effects on cardiovascular system may strengthen the previous suggested conclusion that Khat could be a risk factor of hemorrhagic stroke. They may also reinforce the interpretation of why the hemorrhagic stroke mostly occurs among younger population in Yemen while it mostly occurs among the elderly in the other Middle East countries (Vanwalleghem et al., 2006; Sallam et al., 2009; Kulkarni et al., 2012; El-Hajj et al., 2016).

Therefore, this study is important and can be a clinical guideline for physicians in preventing or at least decreasing the complications associated with cerebrovascular perfusion resulting from chronic Khat chewing, particularly among those with known cardiovascular disorders.

Further studies are recommended to address the B-mode sonography of carotid arteries and to use transcranial Doppler ultrasound technique which can provide measurements of cerebral blood flow with higher temporal resolution (Markus, 2004).

CONCLUSION

Chronic Khat chewing has mostly significant alterations in the blood flow velocities and Doppler indices of CAs (i.e., decreasing the PSVs, RI, PI, and increasing the EDVs), in addition to increasing Flow Volume of ICAs, which proved the relationship between the regular Khat chewing and stroke. Moreover, the negative correlation between carotid Doppler indices and the period of Khat chewing could help in the illustration of the mechanism through which Khat chewing could be a risk factor of hemorrhagic stroke.

ACKNOWLEDGEMENT

We thank the Radiology Department staff in University of Science and Technology Hospital who facilitated the study participants scanning procedures.

REFERENCES

- Abdul-Mughni, A. S., El-Nahla, S. M., Hassan, S. A., & Dessouki, A. A. (2018). Teratogenic effects of Khat (Catha edulis) in New Zealand rabbit. *Journal of Advanced Veterinary and Animal Research*, 5(1), 25-36.
- Agunloye, A. M., & Owolabi, M. O. (2014). Exploring carotid sonographic parameters associated with stroke risk among hypertensive stroke patients compared to hypertensive controls. *Journal of Ultrasound in Medicine*, 33(6), 975-983.
- Al Suwaidi, J., Ali, W. M., & Aleryani, S. L. (2013). Cardiovascular complications of Khat. Clinica Chimica Acta, 419, 11-14.
- Al'Absi, M., Khalil, N. S., Al Habori, M., Hoffman, R., Fujiwara, K., & Wittmers, L. (2013). Effects of chronic khat use on cardiovascular, adrenocortical, and psychological responses to stress in men and women. *The American Journal on Addictions*, 22(2), 99-107.

- Ali, W. M., Al Habib, K. F., Al-Motarreb, A., Singh, R., Hersi, A., Al Faleh, H., ... &Al Suwaidi, J. (2011). Acute coronary syndrome and Khat herbal amphetamine use: An observational report. *Circulation* 124(24), 2681-2689.
- Al-Motarreb, A., Al-Habori, M., & Broadley, K. J. (2010). Khat chewing, cardiovascular diseases and other internal medical problems: The current situation and directions for future research. *Journal of Ethnopharmacology*, 132(3), 540-548.
- Al-Motarreb, A., Briancon, S., Al-Jaber, N., Al-Adhi, B., Al-Jailani, F., Salek, M. S., & Broadley, K. J. (2005). Khat chewing is a risk factor for acute myocardial infarction: A case-control study. *British Journal of Clinical Pharmacology*, 59(5), 574-581.
- Andualem, M. A., Hassen, T. S., & Yemane, T. (2002). Effect of Khat (Catha edulis Forsk) on blood pressure & heart rate, a community based study. *Ethiopian Journal of Health Development*, 16(3), 325-334.
- Attafi, M. (2018). Analysis of cathinone and cathine in urine sample of Khat chewer presenting with hemorrhagic stroke. *Journal of Medicinal Chemistry and Toxicology*, 3(1), 15-18.
- Balint, E. E., Falkay, G., & Balint, G. A. (2009). Khat-a controversial plant. Wiener Klinische Wochenschrift, 121(19-20), 604-614.
- Bamekhlah, R. M., Bin-Nabhan, A. S., & Musaian, N. S. (2014). Risk factors and clinical presentation of stroke in Mukalla, Hadhramout, Republic of Yemen. *Alandalus Journal for Applied Sciences*, 391(3567), 1-19.
- Benois, A., Raynaud, L., Coton, T., Petitjeans, F., Hassan, A., Ilah, A., ... & Leberre, J. (2009). Morbidity and mortality after intensive care management of hemorrhagic stroke in Djibouti. *Medecine Tropicale: Revue Du Corps De Sante Colonial*, 69(1), 41-44.
- Blanco, P. (2015). Volumetric blood flow measurement using Doppler ultrasound: concerns about the technique. Journal of Ultrasound, 18(2), 201-204.
- Chow, M. J., Mondonedo, J. R., Johnson, V. M., & Zhang, Y. (2013). Progressive structural and biomechanical changes in elastin degraded aorta. *Biomechanics and Modeling in Mechanobiology*, 12(2), 361-372.
- Dachew, B. A., Bifftu, B. B., & Tiruneh, B. T. (2015). Khat use and its determinants among university students in northwest Ethiopia: A multivariable analysis. *International Journal of Medical Science and Public Health*, 4(3), 319-323.
- El-Hajj, M., Salameh, P., Rachidi, S., & Hosseini, H. (2016). The epidemiology of stroke in the Middle East. *European Stroke Journal*, 1(3), 180-198.
- Geta, T. G., Woldeamanuel, G. G., Hailemariam, B. Z., & Bedada, D. T. (2019). Association of chronic khat chewing with blood pressure and predictors of hypertension among adults in Gurage Zone, Southern Ethiopia: A comparative study. *Integrated Blood Pressure Control*, 12, 33-42.
- Getahun, W., Gedif, T., & Tesfaye, F. (2010). Regular Khat (*Catha edulis*) chewing is associated with elevated diastolic blood pressure among adults in Butajira, Ethiopia: A comparative study. *BMC Public Health*, 10(1), 1-8.
- Hassan, N. A. G. M., Gunaid, A. A., & Murray-Lyon, I. M. (2007). Khat [*Catha edulis*]: Health aspects of Khat chewing. *EMHJ-Eastern Mediterranean Health Journal*, 13(3), 706-718.

Ameen Mohsen Amer, Elsafi Ahmed Abdalla and Caroline Edward Ayad

- Hassan, N. A., Gunaid, A. A., El-Khally, F. M., Al-Noami, M. Y., & Murray-Lyon, I. M. (2005). Khat chewing and arterial blood pressure: A randomized controlled clinical trial of alpha-1 and selective beta-1 adrenoceptor blockade. *Saudi Medical Journal*, 26(4), 537-541.
- Homma, S., Sloop, G. D., & Zieske, A. W. (2009). The effect of age and other atherosclerotic risk factors on carotid artery blood velocity in individuals ranging from young adults to centenarians. *Angiology*, 60(5), 637-643.
- Ibrahim, M., Gameraddin, M., & Malik, B. H. A. (2017). Doppler assessment of the effect of chewing Qat on hemodynamics of the common carotid arteries. *Journal of Medical Sciences*, 17(2), 95-101.
- Kalix, P. (1990). Pharmacological properties of the stimulant Khat. *Pharmacology and Therapeutics*, 48(3), 397-416.
- Kirsch, J. D., Mathur, M., Johnson, M. H., Gowthaman, G., & Scoutt, L. M. (2013). Advances in transcranial Doppler US: Imaging ahead. *Radiographics*, 33(1), E1-E14.
- Krejcie, R. V., & Morgan, D. W. (1970). Determining sample size for research activities. *Educational and Psychological Measurement*, 30(3), 607-610.
- Kulkarni, S. V., Mughani, Y. A. A., Onbol, E. H. A., & Kempegowda, P. (2012). Khat and stroke. Annals of Indian Academy of Neurology, 15(2), 139-140.
- Makwana, M. B., Mistri, A., & Patel, V. J. (2017). Physiological assessment of common carotid artery resistive index to evaluate different risk factors for the development of cerebrovascular stroke. *International Journal Of Basic And Applied Physiology*, 6(1), 60-66.
- Markus, H. S. (2004). Cerebral perfusion and stroke. *Journal of Neurology, Neurosurgery and Psychiatry*, 75(3), 353-361.
- Mega, T. A., & Dabe, N. E. (2017). Khat (*Catha edulis*) as a risk factor for cardiovascular disorders: Systematic review and meta-analysis. *The Open Cardiovascular Medicine Journal*, 11, 146-155.
- Numan, N. (2012). The green leaf: Khat. World Journal of Medical Sciences, 7(4), 210-223.
- Pourcelot, L. (1976). Diagnostic ultrasound for cerebral vascular diseases. In J. Donald & S. Levis (Eds.), *Present and future of diagnostic ultrasound* (pp. 141-147). Rotterdam, Netherlands: Kooyker Scientific Publications.
- Russo, K. E., Hall, W., Chi, O. Z., Sinha, A. K., & Weiss, H. R. (1991). Effect of amphetamine on cerebral blood flow and capillary perfusion. *Brain Research*, 542(1), 43-48.
- Sallam, A. R., Al-Aghbari, K., & Awn, H. (2009). The clinical profile of stroke: a Yemeni experience. Jordan Medical Journal, 43(2), 115-121.
- Tesfaye, F., Byass, P., Wall, S., Berhane, Y., & Bonita, R. (2008). Peer reviewed: Association of smoking and Khat (*Catha edulis* Forsk) use with high blood pressure among adults in Addis Ababa, Ethiopia, 2006. *Preventing Chronic Disease*, 5(3), 1-11.
- Vanwalleghem, I. E., Vanwalleghem, P. W., & De Bleecker, J. L. (2006). Khat chewing can cause stroke. *Cerebrovascular Diseases*, 22(2-3), 198-200.

- Wabe, N. T. (2011). Chemistry, pharmacology, and toxicology of Khat (*Catha edulis* forsk): A review. *Addiction and Health*, 3(3-4), 137-149.
- Westover, A. N., McBride, S., & Haley, R. W. (2007). Stroke in young adults who abuse amphetamines or cocaine: A population-based study of hospitalized patients. *Archives of General Psychiatry* 64(4), 495-502.
- Woo, D., Haverbusch, M., Sekar, P., Kissela, B., Khoury, J., Schneider, A., ... & Broderick, J. (2004). Effect of untreated hypertension on hemorrhagic stroke. *Stroke*, 35(7), 1703-1708.
- World Bank. (2007). Yemen toward Qat demand reduction. Report no. 39738-YE. Washington, D.C.: World Bank.
- Yazici, B., Erdogmus, B., & Tugay, A. (2005). Cerebral blood flow measurements of the extracranial carotid and vertebral arteries with Doppler ultrasonography in healthy adults. *Diagnostic and Interventional Radiology*, 11(4), 195-198.
- Yehia, M. (2015). *Effects of Qat consumption on blood pressure and cardiac rhythm among hypertensive and ischaemic heart disease subjects* (Doctoral dissertation). University of Khartoum, Khartoum, Sudan.